# Vancomycin-resistant Enterococcus Ventriculitis in a Child

Nejmi Kıymaz, Burhan Oral Güdü , Metehan Eseoğlu, İsmail Demir

#### ABSTRACT

One of the most frequently encountered problems associated with ventriculoperitoneal (VP) shunts which are used in the treatment of hydrocephaly is infection. Staphylococcus is considered the most prominent factor in VP shunt infections; Enterococcus is less likely to cause ventriculitis in such patients. A shunt ventriculitis was demonstrated in a 1.5-year-old boy. The VP shunts was removed and an external ventricular drainage system was inserted. Subsequently empiric vancomycin and cephotaxime treatment was started. Vancomycin-resistant Enterococcus faecium (VREF) began to proliferate in the cerebrospinal fluid culture, and therefore we initiated linezolid and imipenem therapy by the intravenous route. The patient underwent a VP shunt operation 45 days after. In this study, successful therapy with linezolid in VP shunt ventriculitis due to VREF is presented.

Key words: Child, ventriculitis, linezolid

## Bir Çocukta Vankomisin Dirençli Enterokok Ventrikülit

#### ÖZET

Hidrosefalinin tedavisinde yaygın olarak kullanılan ventrikülo-peritoneal (VP) şantlarda, karşılaşılan zorlukların başında şant effeksiyonları gelmektedir. VP şant enfeksiyonuna bağlı ventrikülit tespit ettiğimiz 1,5 yaşındaki erkek hastada VP şantı çıkarıp, eksternal ventriküler drenaja aldık. Ampirik olarak vankomisin ve sefotaksim tedavisi başlandı. Beyin omurilik sıvısı kültüründe vankomisine rezistans enterobakter facium üremesi üzerine intravenöz linezolid ve imipenam tedavisi başlandı. 45 gün sonra hastaya tekrar VP şant takıldı. Bu çalışmada vankomisine rezistans enterokok ventrikülitinin linezolid ile başarılı tedavisini sunduk.

Anahtar kelimeler: Çocuk, ventrikülit, linezolid

## INTRODUCTION

One of the most important difficulties encountered with ventriculoperitoneal (VP) shunts, which are widely used in the treatment of hydrocephaly, is infection. Shunt infections occur in 0.17%-33% of cases and the mortality rate is 10%-13% (1,2). The most frequent pathogen underlying VP infections is coagulase-negative Staphylococcus; Enterococcus is a rare pathogen in VP infections (3,4). Clinically, Enterococcus may frequently cause urinary tract infections and urosepsis, while central nervous system infections are uncommon (5). There are only a few number of cases in the literature in which linezolid has been used in the treatment of VP shunt

Department of Neurosurgery, University of Yuzuncu Yil, School of Medicine, Van, Turkey

Received: 09.06.2012, Accepted: 25.03.2013

ventriculitis due to Enterococcus faecium (VREF), a microorganism resistant to vancomycin in the pediatric group (6-9). Herein we introduce a treatment of a VP shunt ventriculitis by the means of linezolid.

## CASE

The patient is a one year old boy who referred to our clinic due to a puffiness at the site of the ventriculoperitoneal shunt connector. The patient referred before because of the same complaints and the shunt was revised and the patient was treated at the hospital twice. The patient is conscious, agitated and his body temperature

Correspondence: Nejmi Kıymaz, Yuzuncu Yil Üniversitesi Tip Fakultesi, Arastirma Hastanesi, Beyin Cerrahisi Klinigi, Van,Turkey Phone: 90.432.2164710/6841 - 90.532.4160980

fax: 90.432.2167519 E-mail: nejmikiymaz@yahoo.co.uk - nkiymaz@hotmail.com

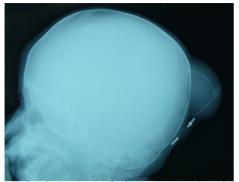

**Figure 1.** Dysfunctional VP shunt proximal catheter located in the collection under the scalp of the cranial lateral graph.

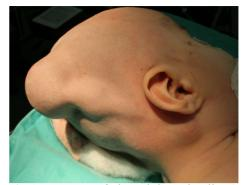

**Figure 3.** Appearance of the subdermal collection of a patient with VP shunt dysfunction prior to surgery.

is 37.2° C while there was no finding related with a stiffen neck. Radiological studies showed that, in direct cranial graphs the proximal catheter was collected under the scalp (Figure 1). In a brain tomography study, it was also found that the proximal catheter came out from the ventricle and was located under the scalp (Figure 2). The patient was diagnosed with a VP shunt dysfunction and immediately underwent surgery (Figure 3). During

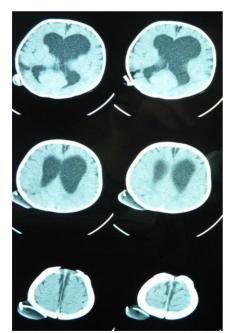

**Figure 2.** Axial-sectioned brain tomography demonstrating a malposition of the VP shunt proximal catheter located under the scalp.

surgery, a culture was obtained from the brain cerebrospinal fluid (CSF) and a direct cell count was performed. A direct microscopic study indicated 400 segmented leukocytes in the brain CSF, which suggested ventriculitis. Therefore, the VP shunt was removed and an external ventricular drainage system (EVDS) was inserted. Empiric vancomycin and meronem were administered. Enterococcus faecium resistant to vancomycin was demonstrated in two CSF cultures and the current therapy regimen was thus changed and a combination of 2 doses of linezolid (20 mg/kg/day) and 4 doses of imipenem (60 mg/kg/day) was started. The EVDS was replaced once every 10 days and the CSF cell count and CSF biochemical analysis were performed on a regular basis. A weekly hemogram and biochemical studies were conducted. Direct microscopic study indicated no cells in the CSF, whereas the CSF biochemical level was appropriate for a shunt insertion and a VP shunt was re-inserted after successful therapy with empiric vancomycin for 20 days, meronem, and linezolid for 10 days and imipenem. The 3-month follow-up was assessed as normal.

## DISCUSSION

VREF is a rare pathogen causing meningitis; VREF arises from nosocomial infections. As the use of wide spectrum antibiotics increases, resistances occur (9). The most frequent problem of a VP shunt is infection. The most frequent shunt infection is caused by S. epidermis, with Staphylococcus aureus ranked second, while Escherichia coli, Klebsiella pneumonia, Proteus, Pseudomonas, and Enterococcus are less frequent (10). Enterococcus is a facultative, anaerobic gram-positive coccus formed in single, dual, or short chains. Enterococcus comprises the normal gastrointestinal system flora. Enterococcus frequently may lead to urinary system infections, intraabdominal and pelvic infections, bacteremia, dermal and soft tissue infections, meningitis, and neonatal sepsis (11). Even though Enterococcus does not have a classic virulence factor, super-infections may occur due to resistant behavior against multiple antibiotics and the use of wide spectrum antibiotics. Enterococcus has an increasing tendency to produce hospital infections. The most important reservoir among patients who are hospitalized is gastrointestinal colonization. Colonization in devices and medical tools may serve as a reservoir. Transmission is possible from patient-to-patient by means of infected healthcare personnel. Vancomycin resistance observed in nosocomial Enterococcus infections has increased in the past 10 years, and therefore a necessity has emerged to use a new group of antibiotics. Linezolid, chloramphenicol, and quinupristin/dalfopristin are used in the treatment of VREF infections (12). The mentioned antibiotics were used successfully in the treatment of VREF that proliferated in two separate CSF cultures from our patient, as VREF was sensitive against linezolid and imipenem. Kremery et al. (13) described the major risk factors in the development of meningitis, including a neurosurgical operation (70%), VP shunt (42.9%), previous administration of wide spectrum antibiotics, use of central venous catheters, low birth weight, and the use of total parenteral nutrition. In our case, our patient had undergone a VP shunt revision and was treated with ceftriaxone and ampicillin, which were assessed as risk factors.

Linezolid is the first member of the oxazolidinone family and inhibits protein synthesis by connecting to the 50s ribosomal unit. The drug possesses a bacteriostatic effect. Linezolid can be used in adults and children with VREF infections, E. faecalis infections, methicillin-resistant S. aureus infections (MRSA), penicillin-resistant S. pneumoniae infections, which include coagulase-negative staaphylococcal and streptococcal infections (14). Linezolid can pass the blood-brain barrier and provide an effective treatment of ventriculitis in sensitive infections in which the concentration in the plasma achieves a ratio of 70% (15). Dose-dependent neutropenia and thrombocytopenia have been reported in adult patients as side effects of linezolid; however, these conditions are less frequent in children. Linezolid may cause a transient bone marrow depression if used over 2 weeks. It is essential to perform weekly blood counts of patients (16). In our case, no differences were observed in the weekly hemogram and biochemical values, which may be considered as side effects.

The presence of a shunt may significantly increase the risk of ventriculitis. The increase in the use of wide spectrum antibiotics and long-term hospitalization accompanied with neurosurgical operations, can lead to nosocomial infections. The therapy regime in a VP shunt ventriculitis is to remove the infected shunt and administer an appropriate antibiotic which is effective on the CSF culture and to re-insert the VP shunt after CSF is sterile. In the present study, it was demonstrated that linezolid is an effective and safe drug in the treatment of a VP shunt ventriculitis during the pediatric term.

#### REFERENCES

- Zemack G, Romner B. Seven years of clinical experience with the programmable Codman Hakim valve: a retrospective study of 583 patients. J Neurosurg 2000;92:941-8.
- Choux M, Gentori L, Lang D, Lena G. Shunt implantation: reducing the incidence of shunt infection. J Neurosurg 1992;77:875-80.
- 3. Bremer AA, Darouiche RO. Ventriculoperitoneal shunt infection due to Serratia marcescens. J Infect 2005;50:138-41.
- Enger PO, Svendsen F, Wester K. CSF shunt infections in children: experiences from a population-based study. Acta Neurochir 2003;145:243-8.
- Stevenson KB, Murray EW, Sarubbi FA. Enterococcal meningitis: report of four cases and review. Clin Infect Dis 1994;18:233-9.
- Graham PL, Ampofo K, Saiman L. Linezolid treatment of vancomycin-resistant Enterococcus faecium ventriculitis. Pediatr Infect Dis J 2002;21:798-800.
- 7. Lucas da Silva PS, Neto HM, Sejas LM. Successful Treatment of Vancomycin-Resistant Enterococcus Ventriculitis in a Child BJID 2007;11:297-9.
- 8. Maranich AM, Rajnik M. Successful treatment of vancomycin-resistant enterococcal ventriculitis in a pediatric patient with linezolid. Mil Med 2008;173:927-9.
- Pelz RK, Lipsett PA, Swoboda SM. Vancomycinsensitive and vancomycin-resistant enterococcal infections in the ICU: attributable costs and outcomes. Intensive Care Med 2002;28:692-7.
- 10. Kestle JR, Garton HJ, Whitehead WE, et al. Management of shunt infections: a multicenter pilot study. J Neurosurg 2006;105:177-81.
- 11. Gold HS: Vancomycin-resistant enterococci. mechanisms and clinical observations. Clin Infect Dis 2001;33:210-9.

- Herrero IA, Issa NC, Patel R. Nosocomial spread of linezolid-resistant vancomycin-resistant Enterococcus faecium. N Engl J Med 2002;346:867-9.
- 13. Kremery V, Paradisi F. Pediatric Nosocomial Meningitis Study Group. Nosocomial bacterial and fungal meningitis in children; an eight year national survey reporting 101 cases. Intern J Antimicrob Agents 2000;2:143-7.
- 14. Tan TQ. Update on the use of linezolid: a pediatric perspective. Pediatr Infect Dis J 2004;23:955-6.
- Saiman L, Goldfarb J, Kaplan SA. Safety and tolerability of linezolid in children. Pediatr Infect Dis J 2003;22:193-200.
- Meissner HC, Townsend T, Wenman W. Hematologic effects of linezolid in young children. Pediatr Infect Dis J 2003;22:186-92.